



RACGP

Applied Knowledge Test

Practice Exam 2023.2

Image Booklet

THIS PAGE HAS INTENTIONALLY BEEN LEFT BLANK

Q1



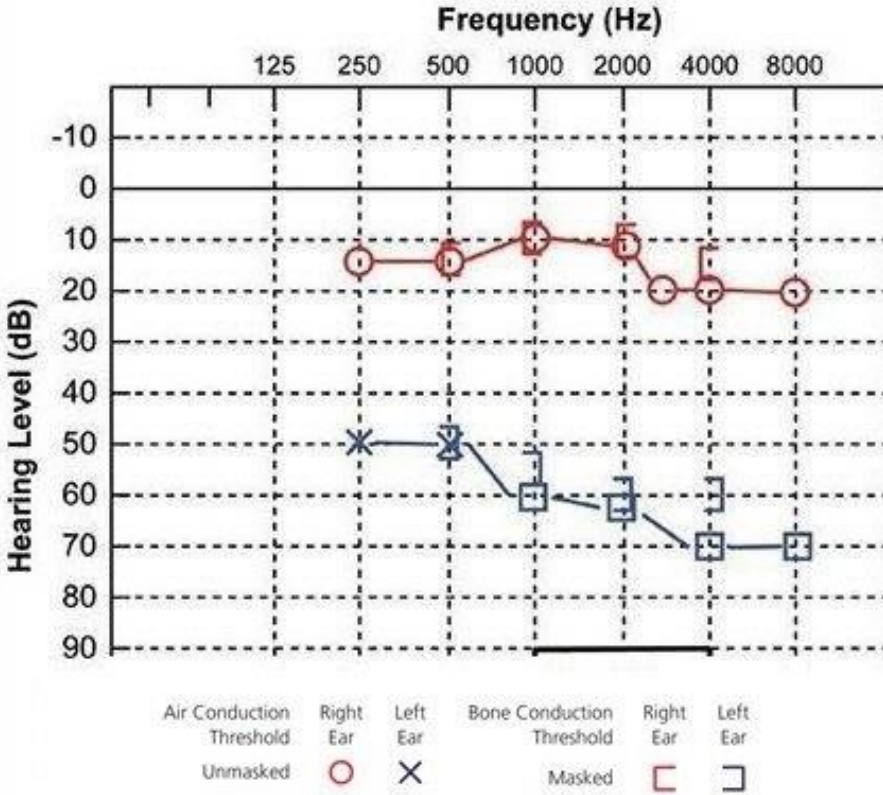

Q5



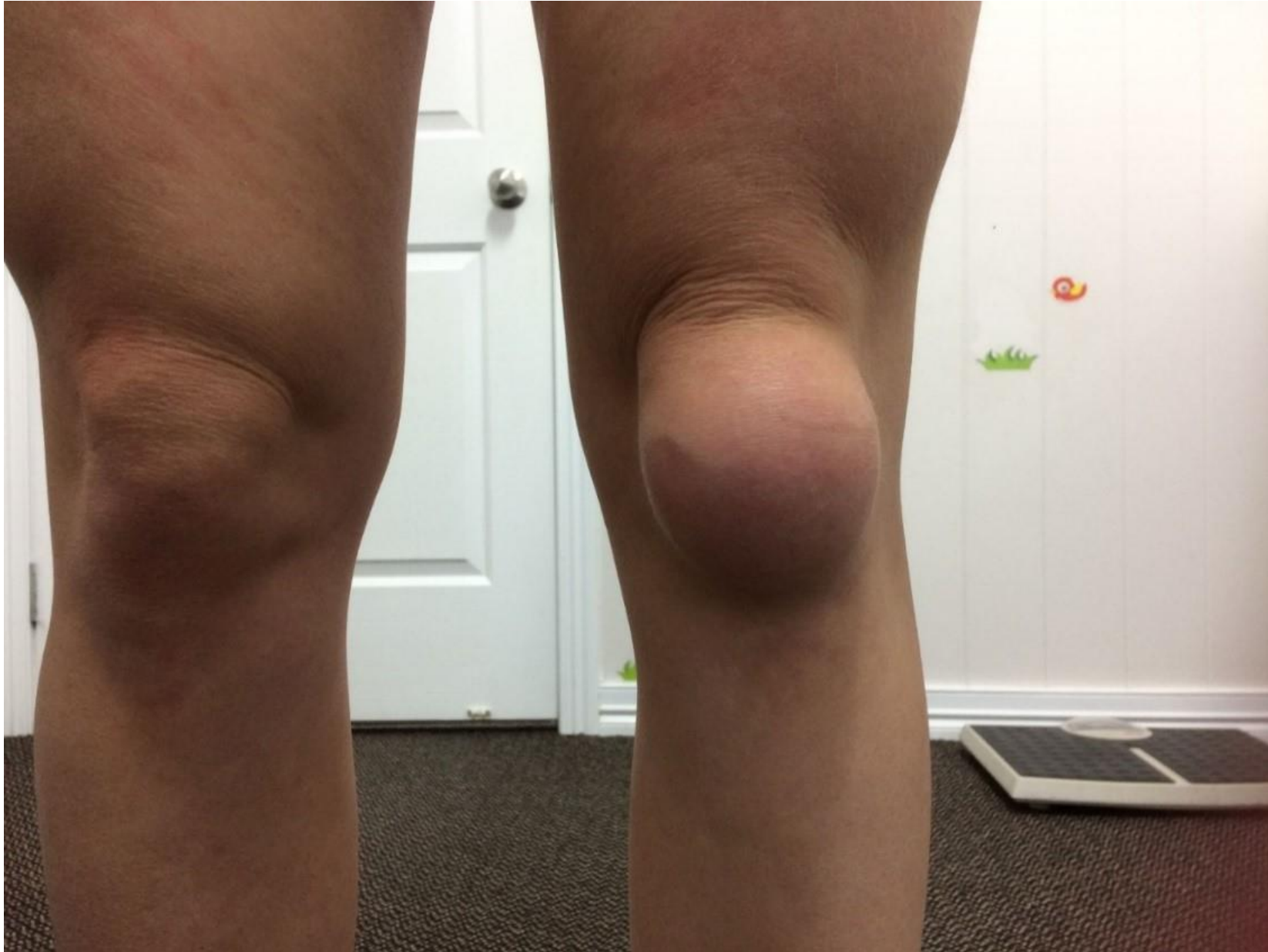

Q6

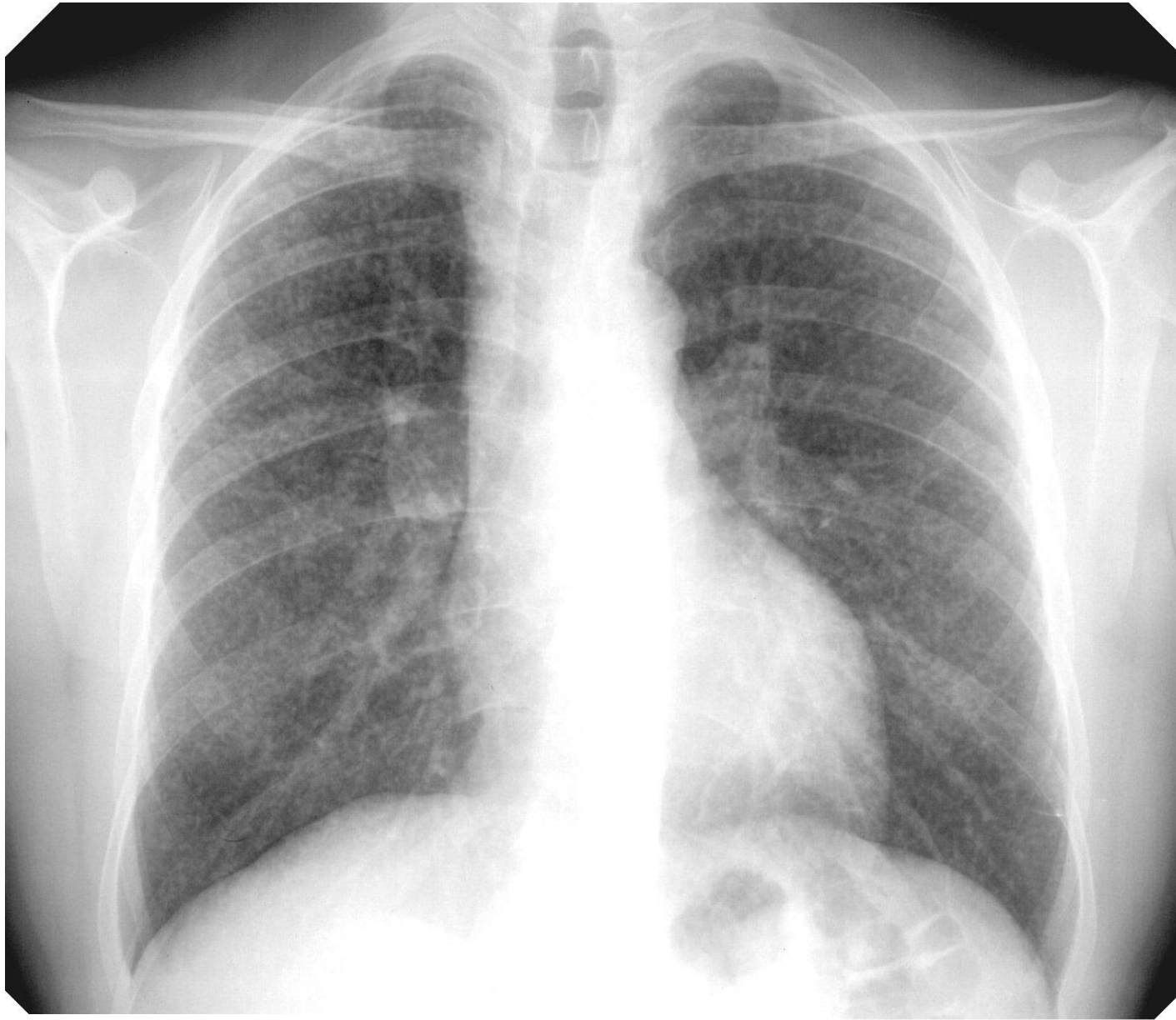

Image: Gumersindorego

Q13



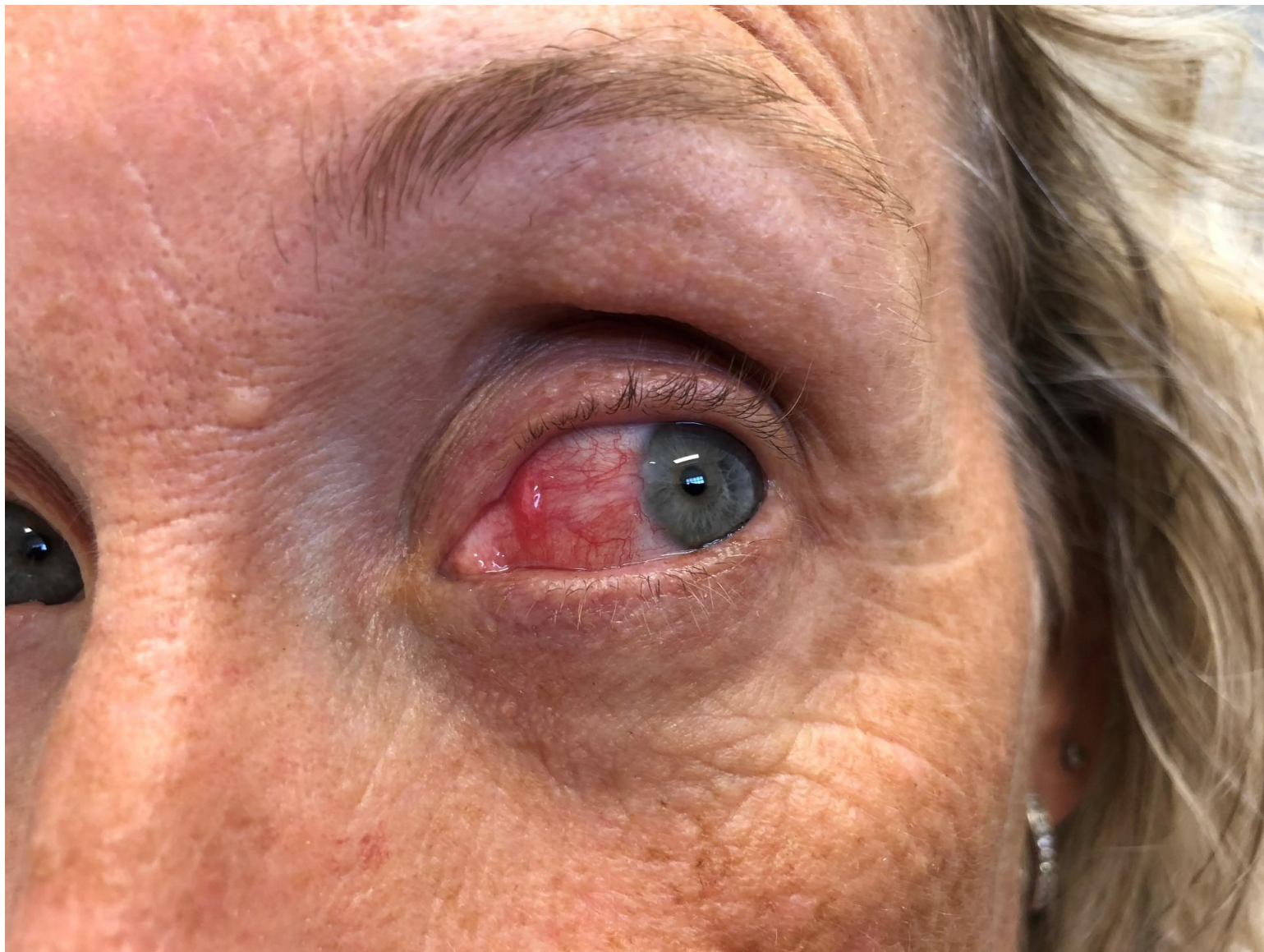

Q14



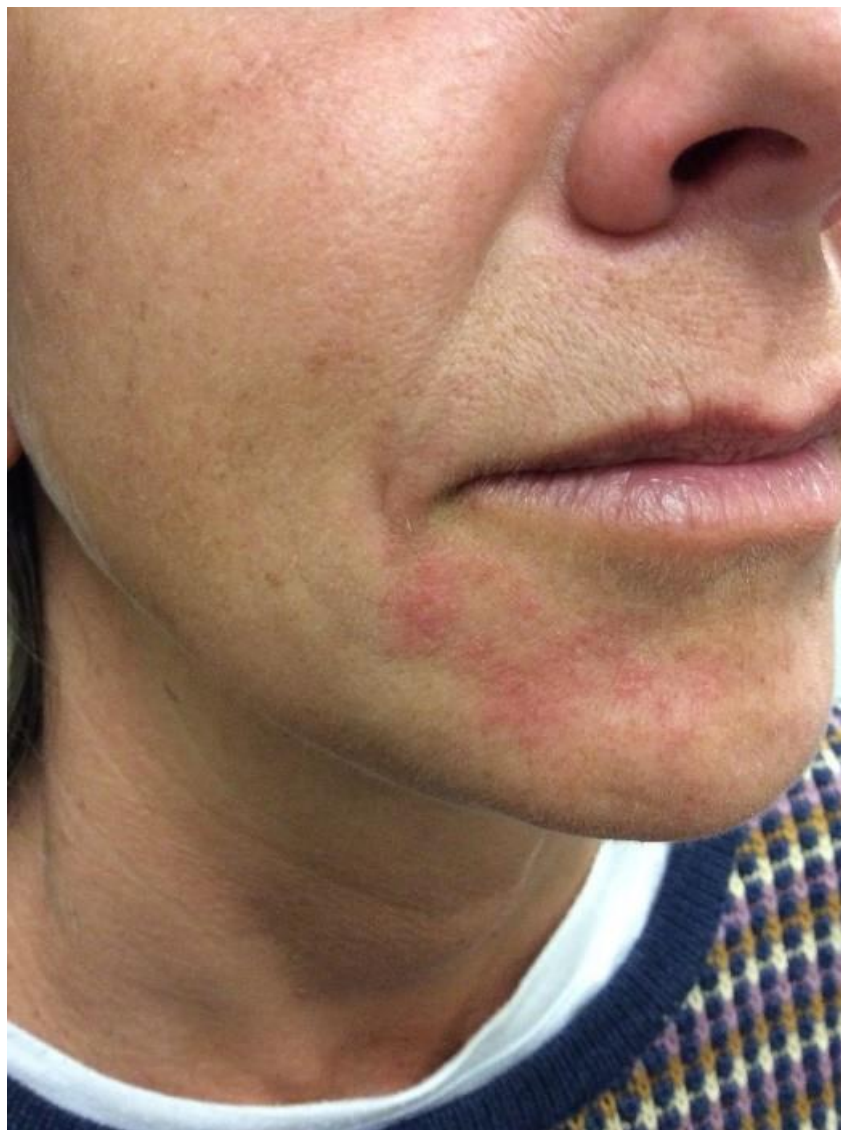

Q19



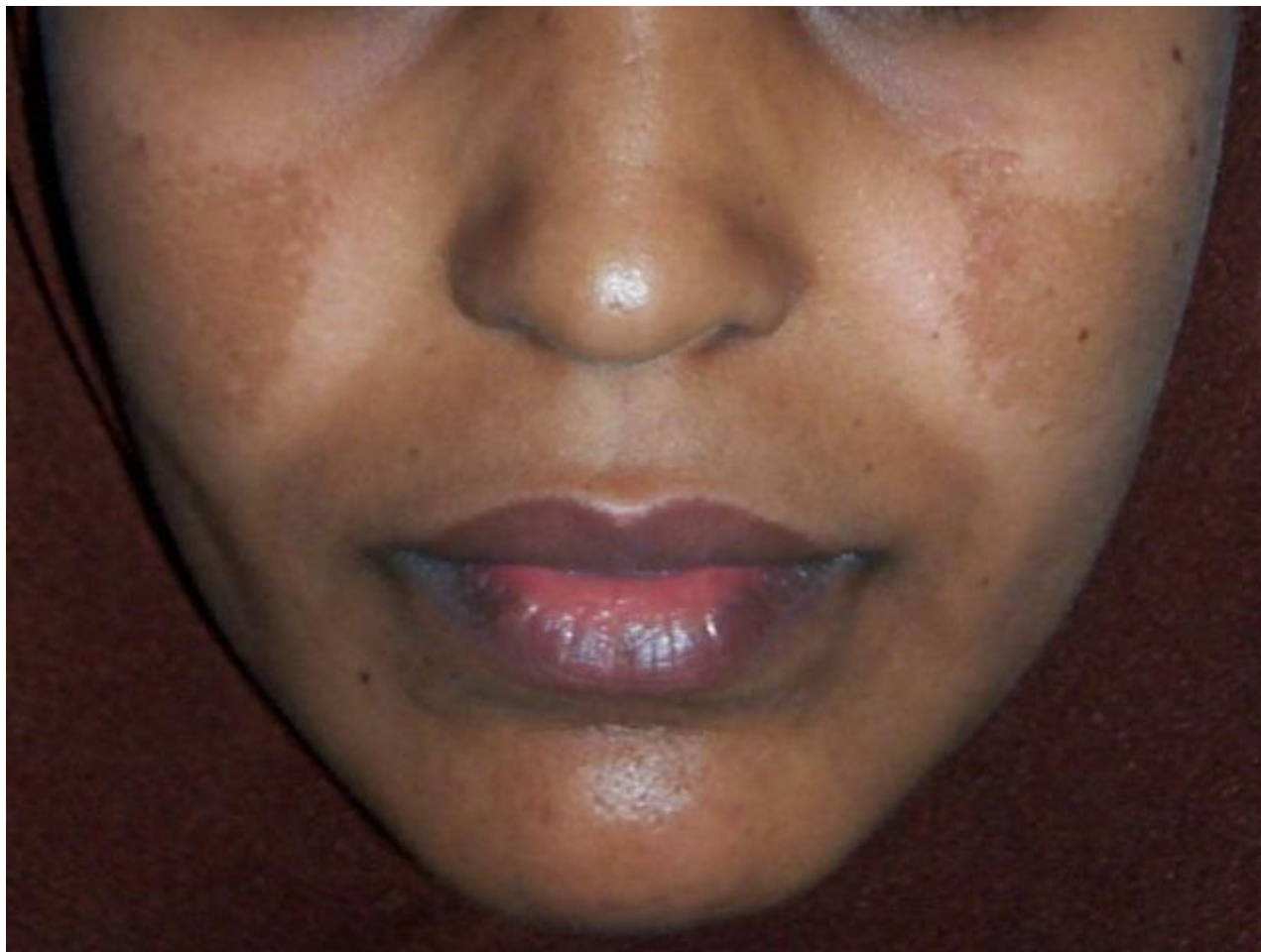

Q22



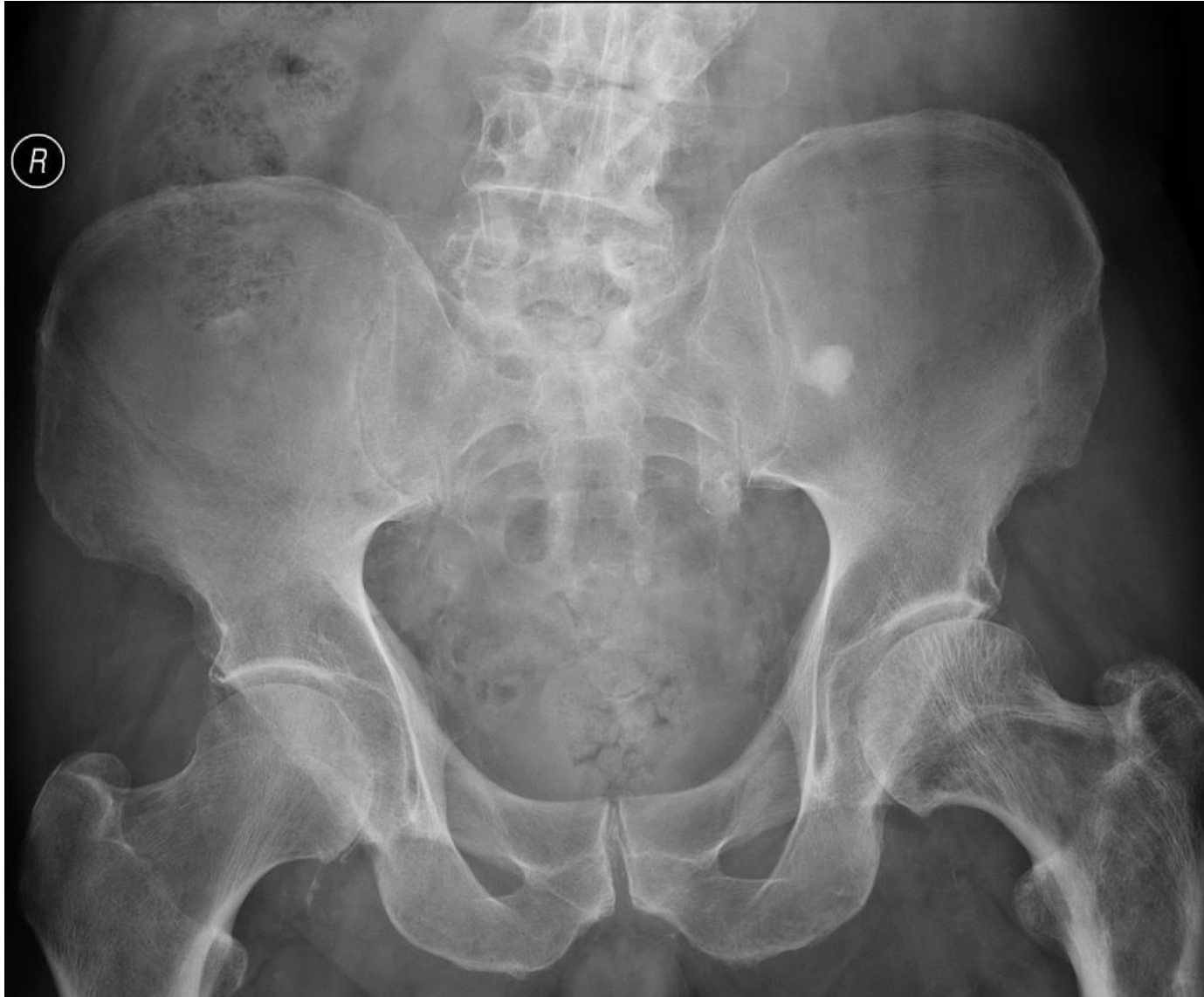

Image: Case courtesy of Dr Derek Smith, Radiopaedia.org, rID: 40489

Q26



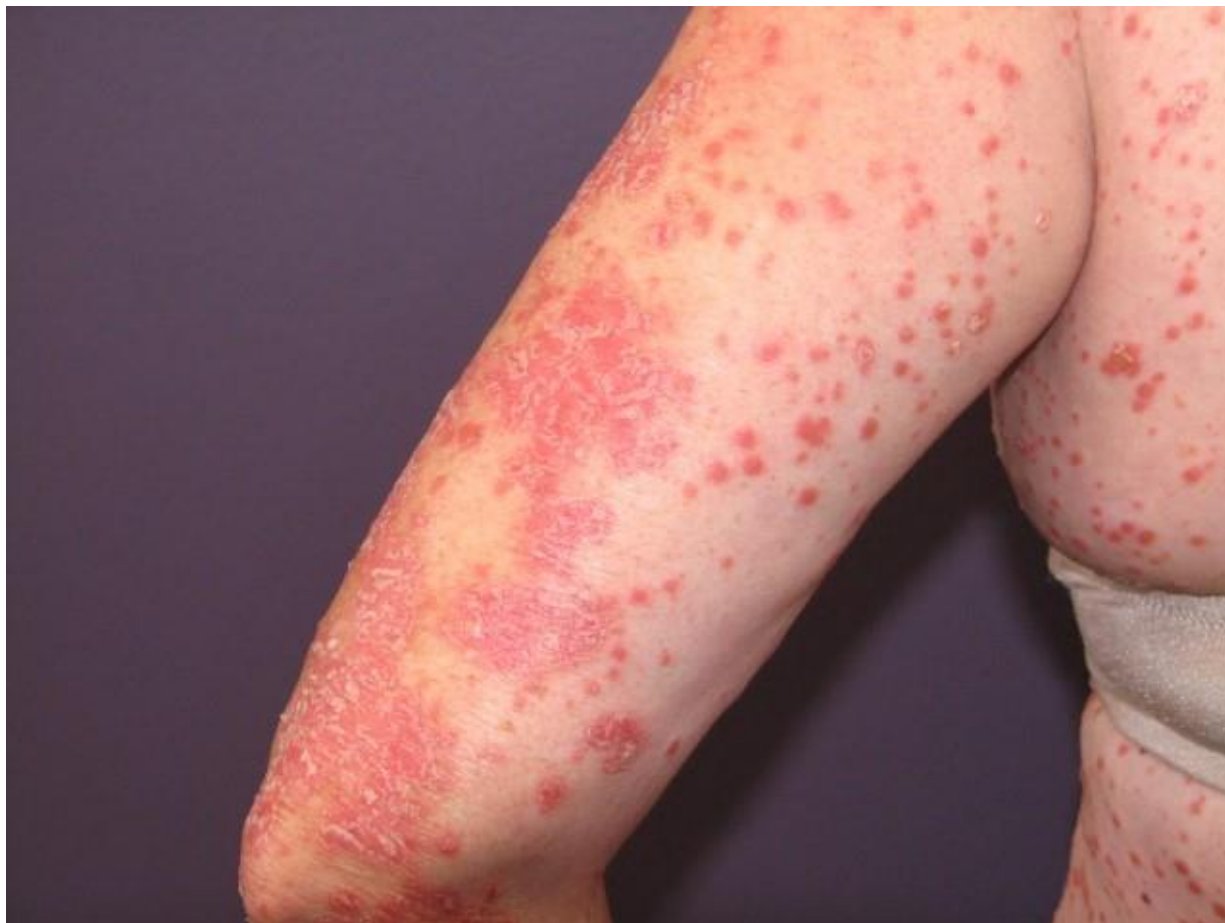

Q28

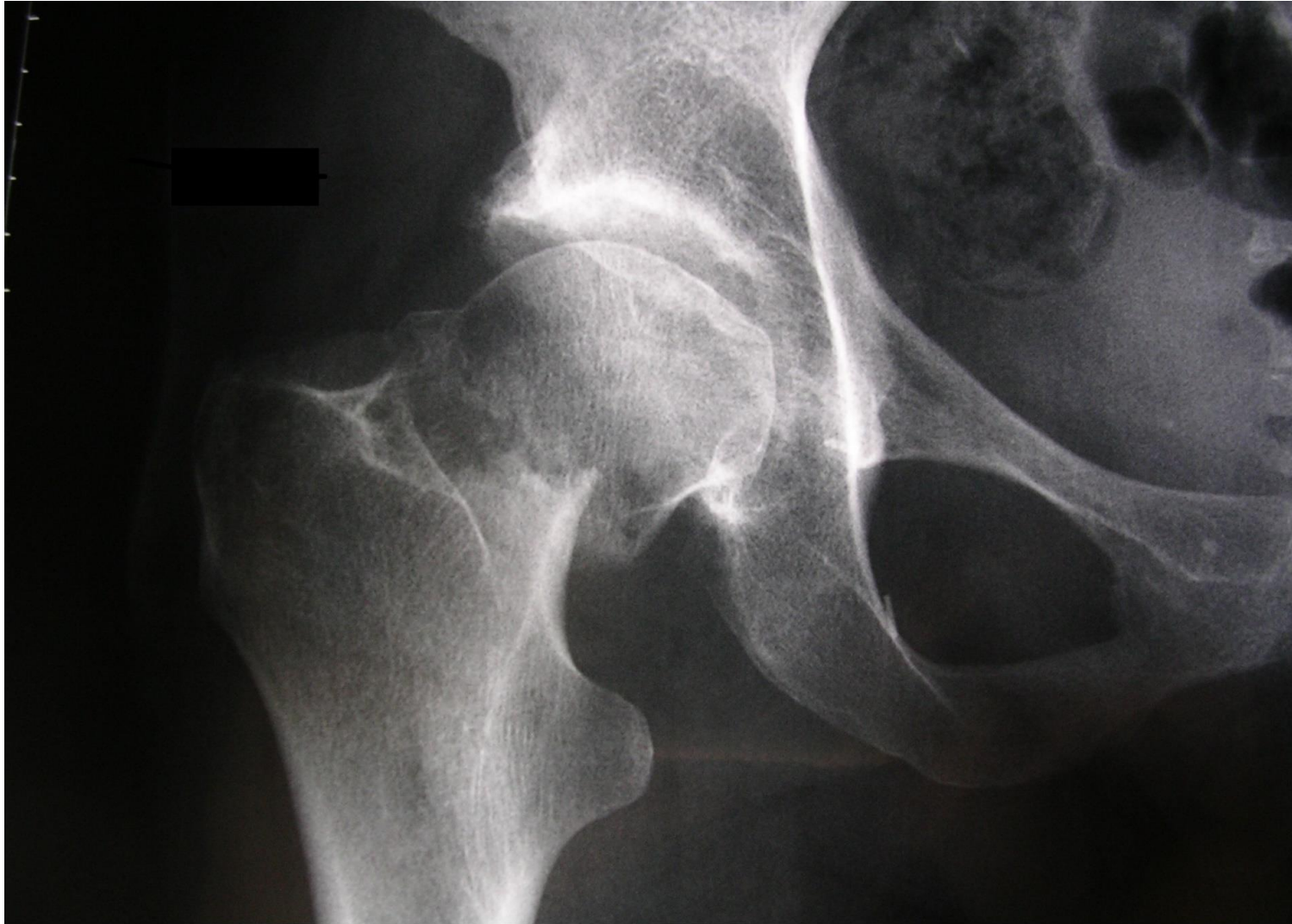

Image: Eucla

Q31



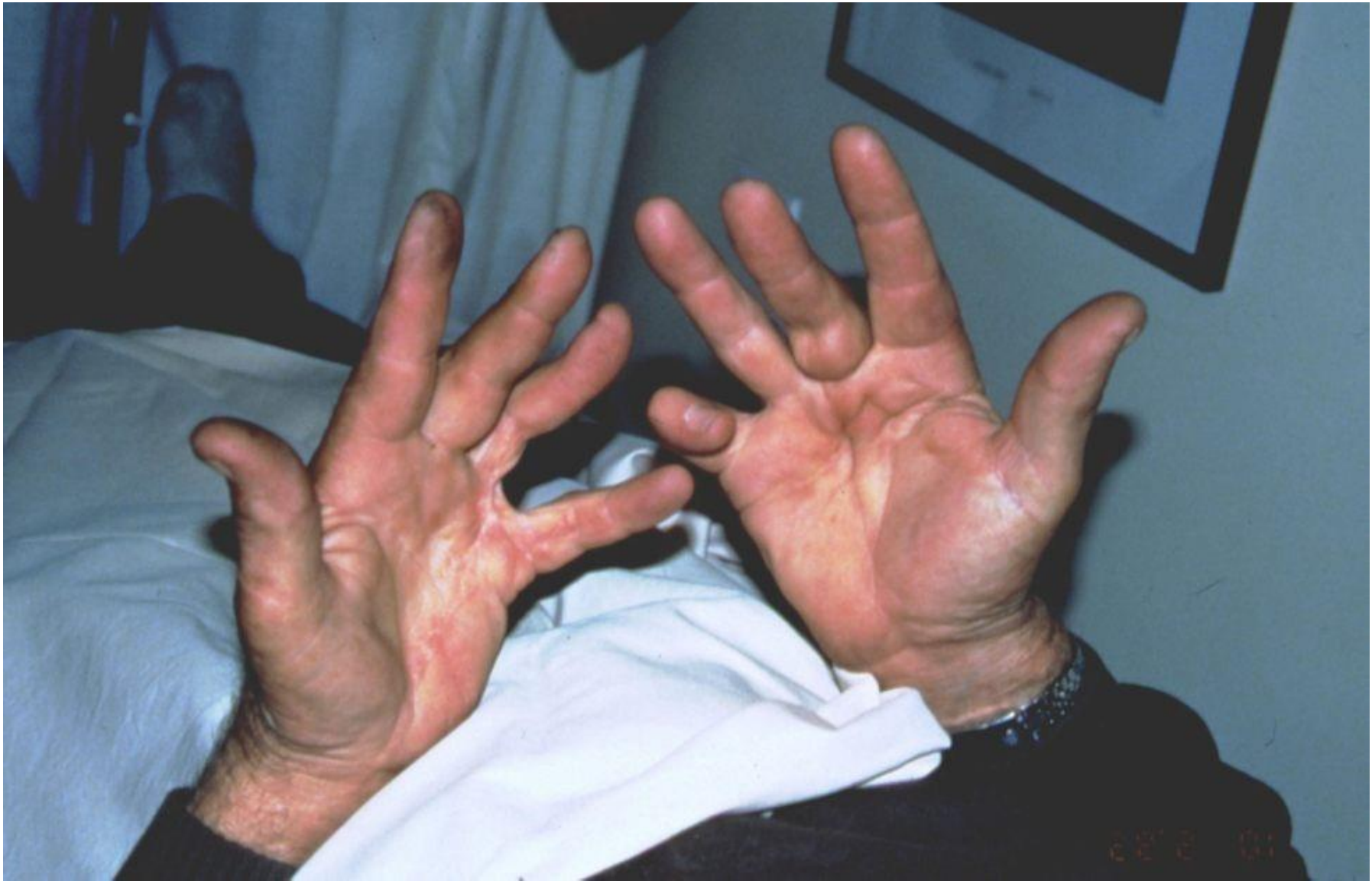

Q35



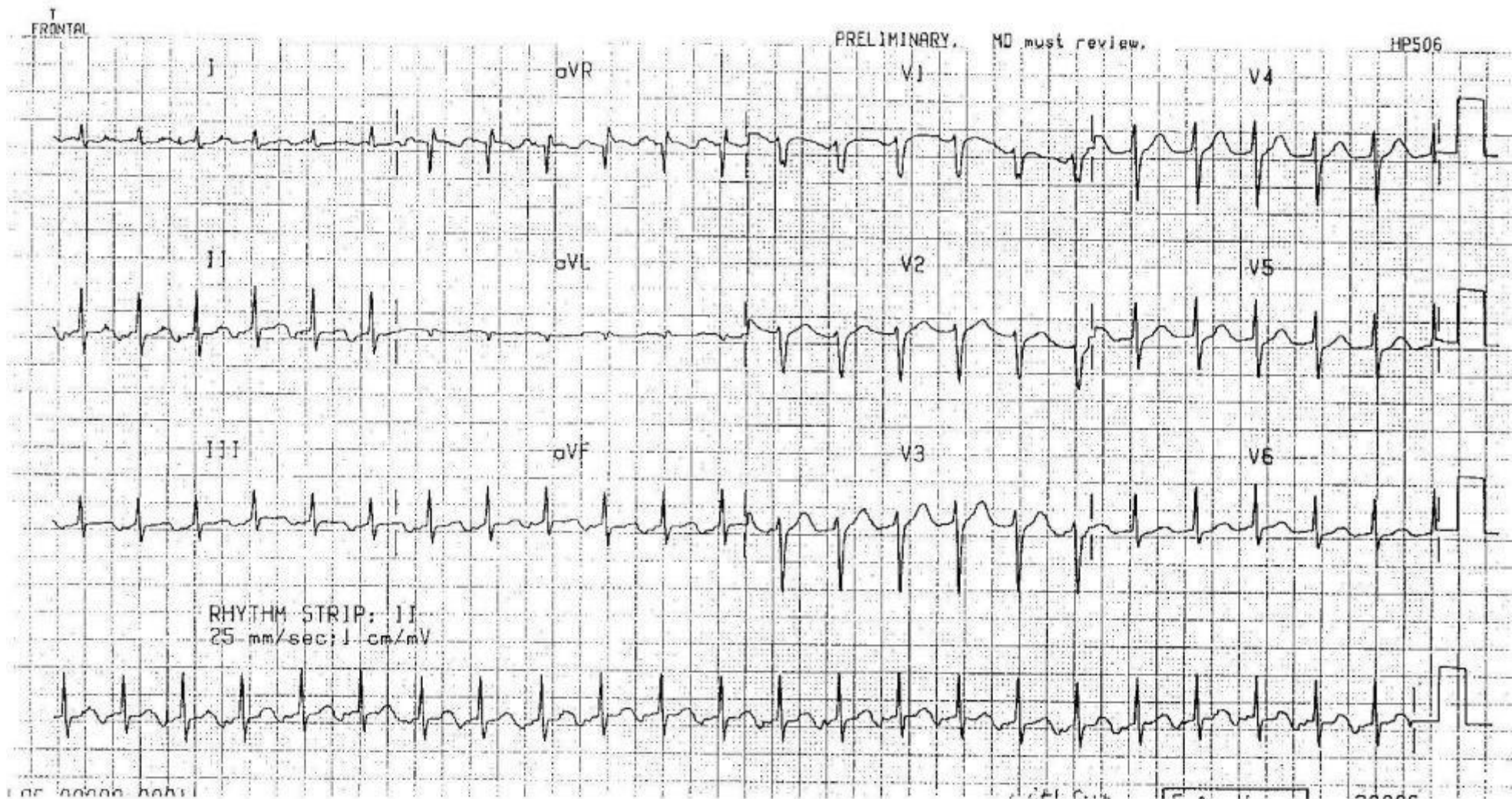

Q38



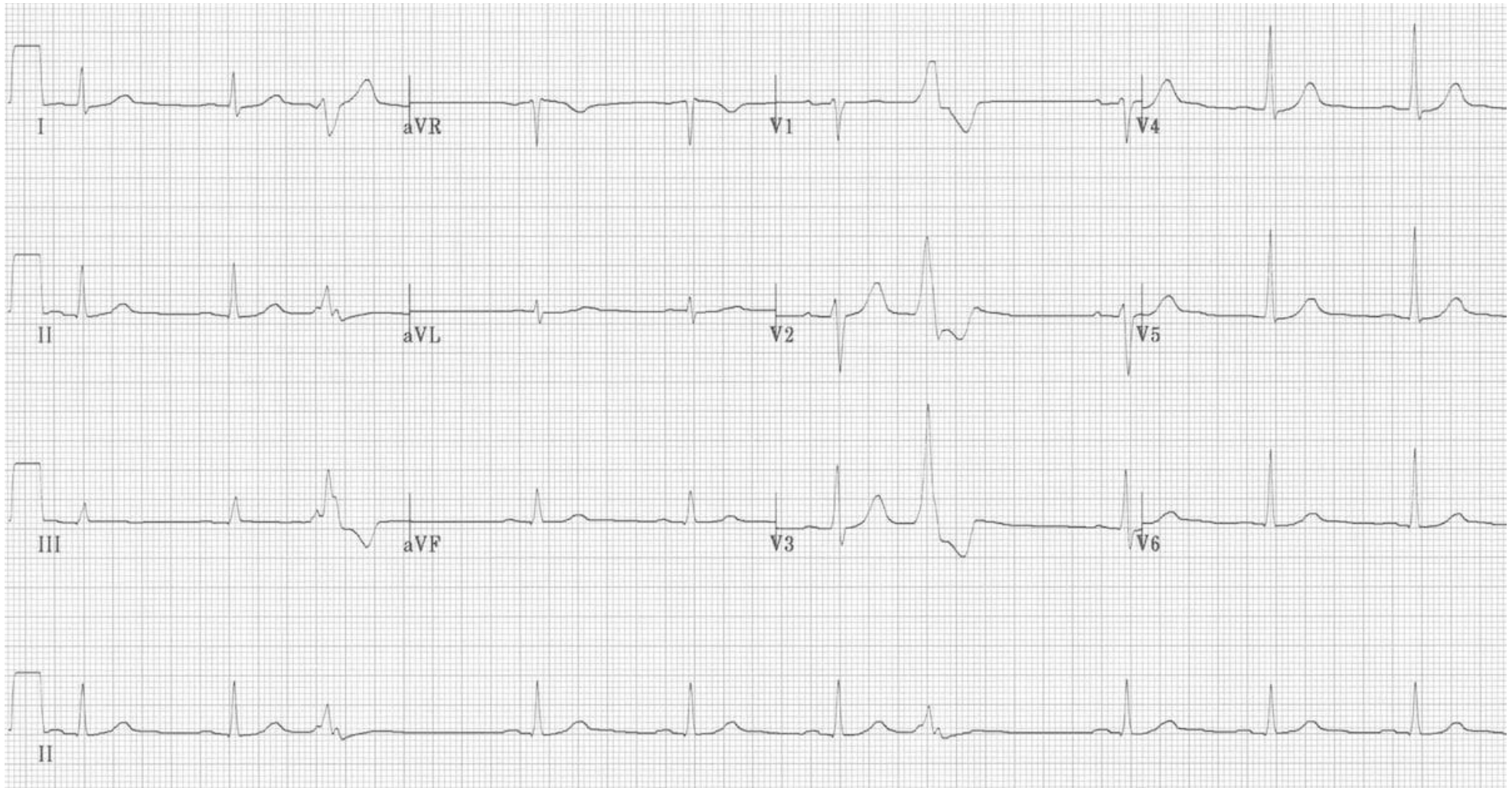

Q40



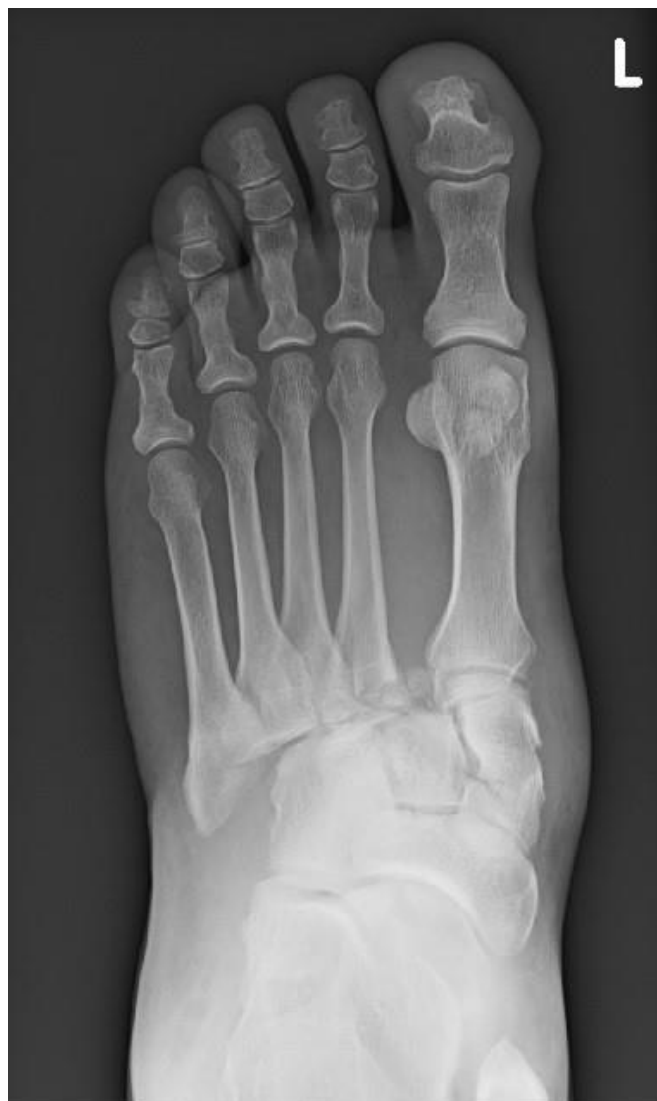

Image: James Heilman, MD

Q44



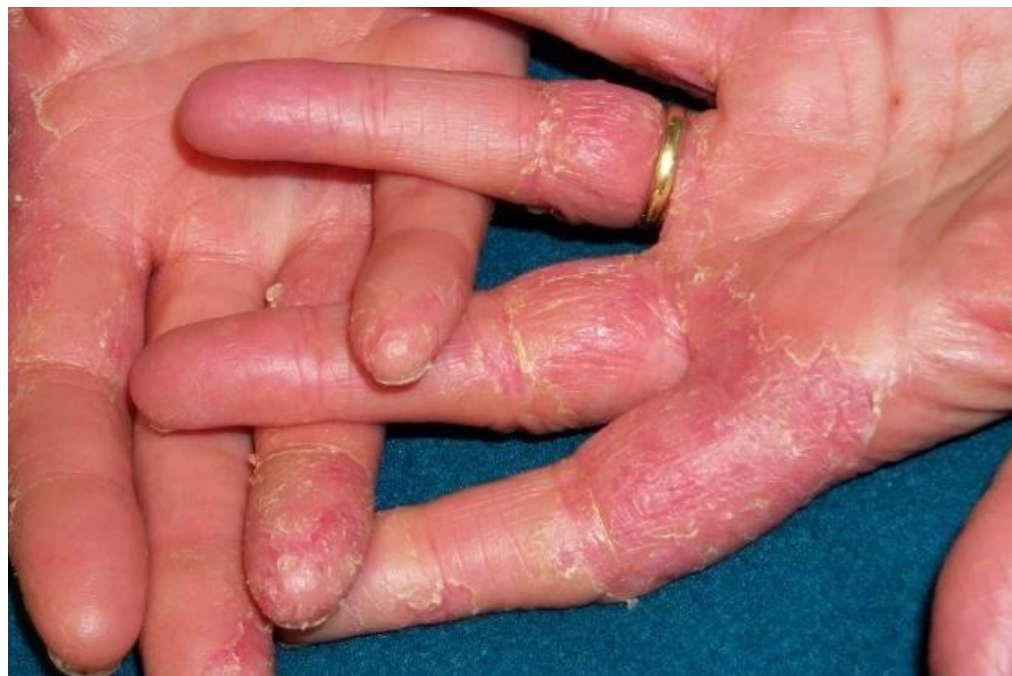

Image: dermnetnz.org

Q56



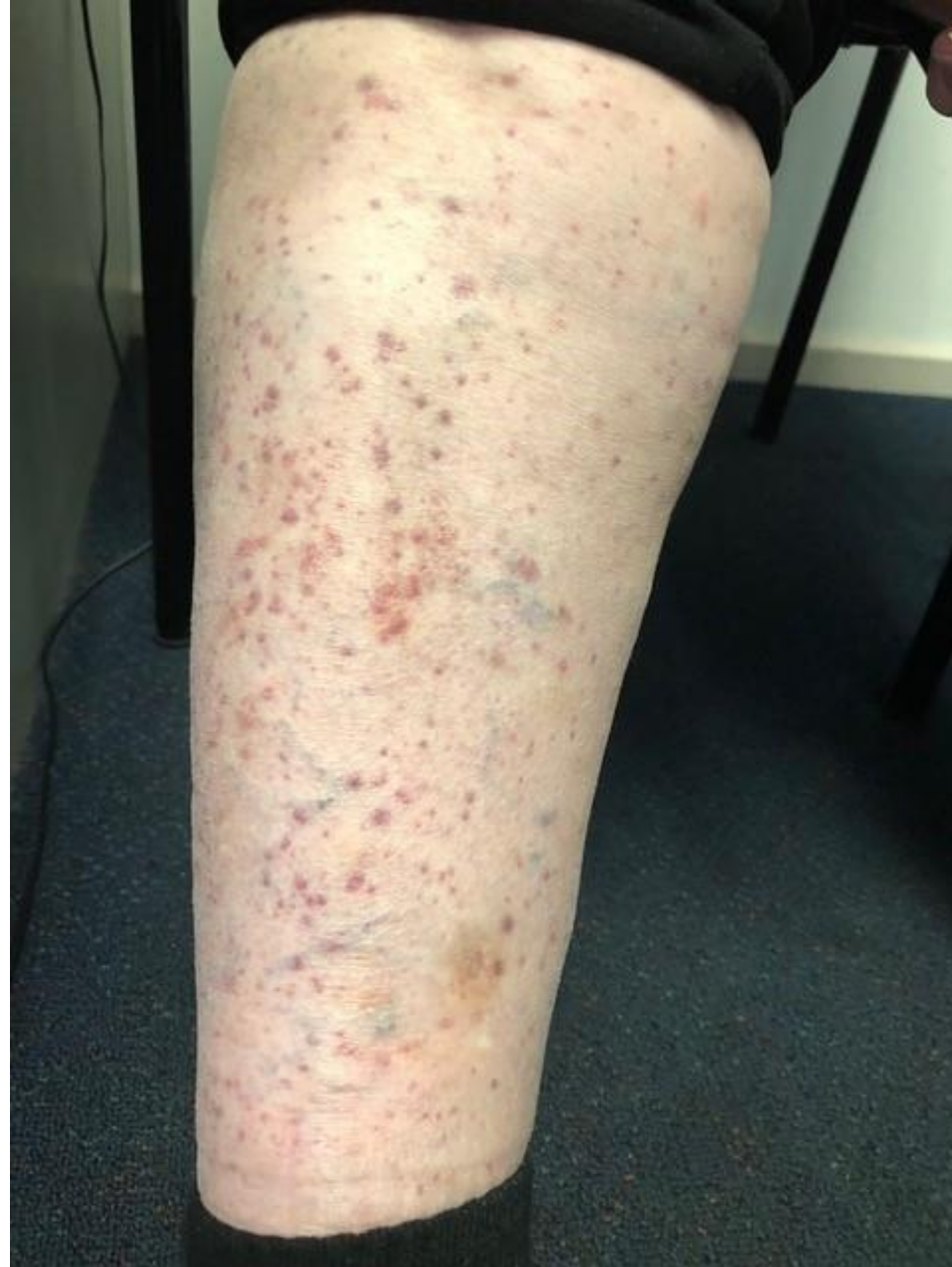

Q57



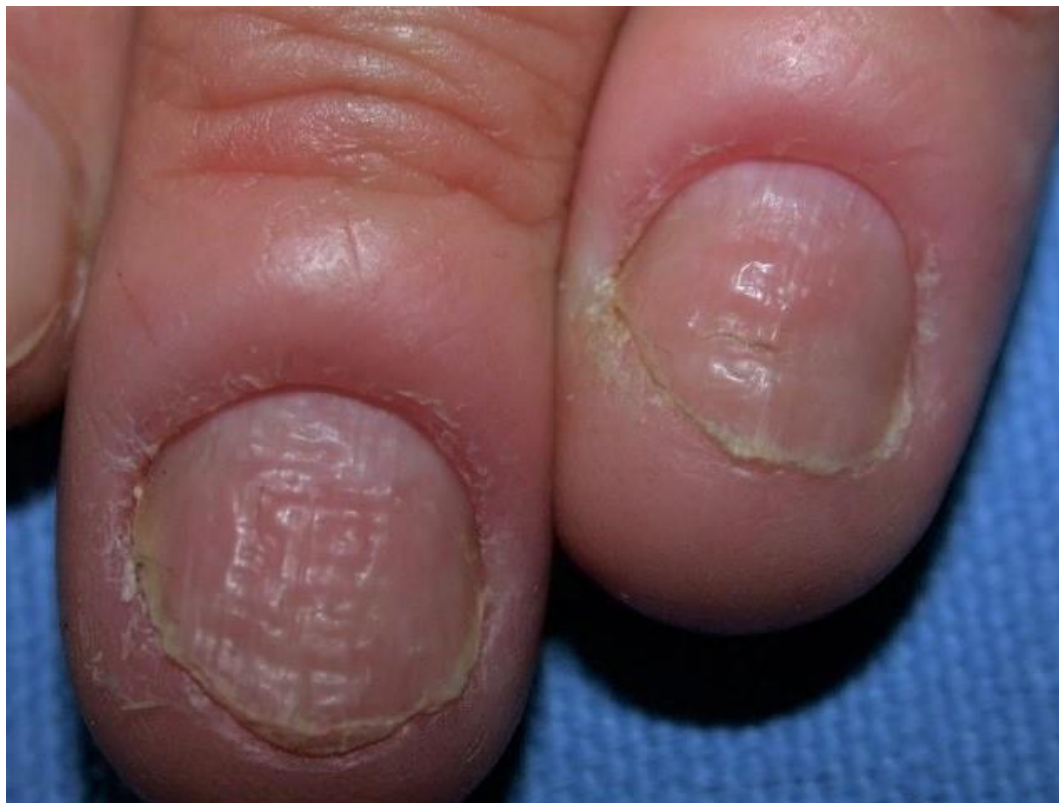

Q59 (1 of 2)



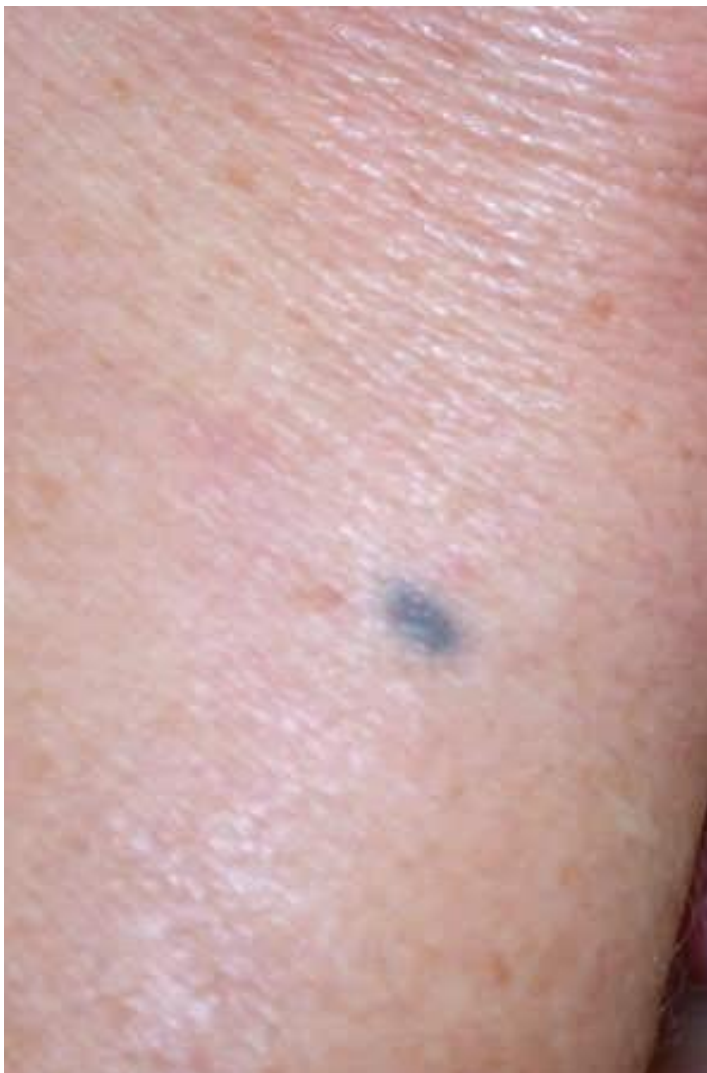

Image: dermnetnz.org

Q59 (2 of 2)



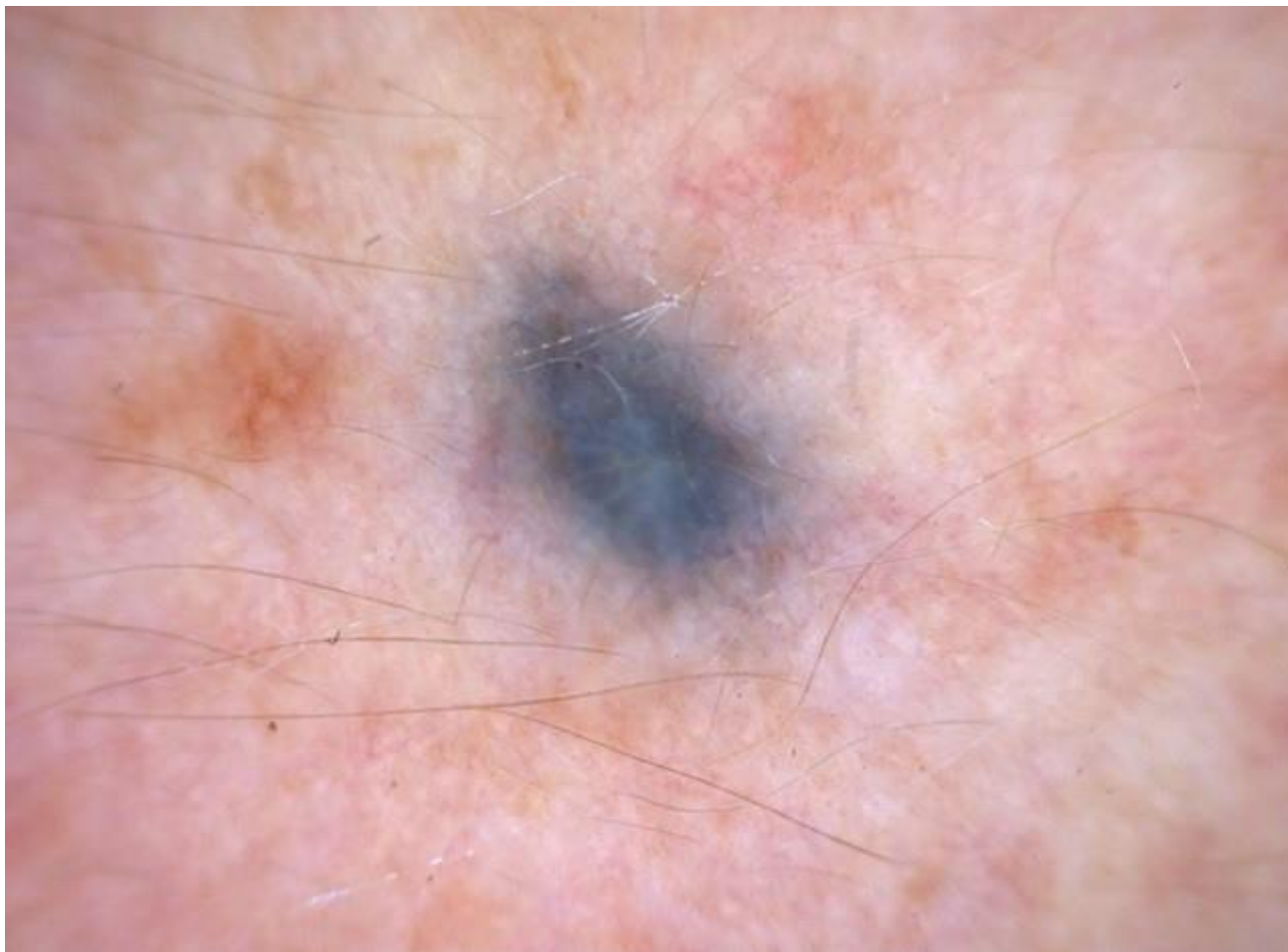

Image: dermnetnz.org

Q60



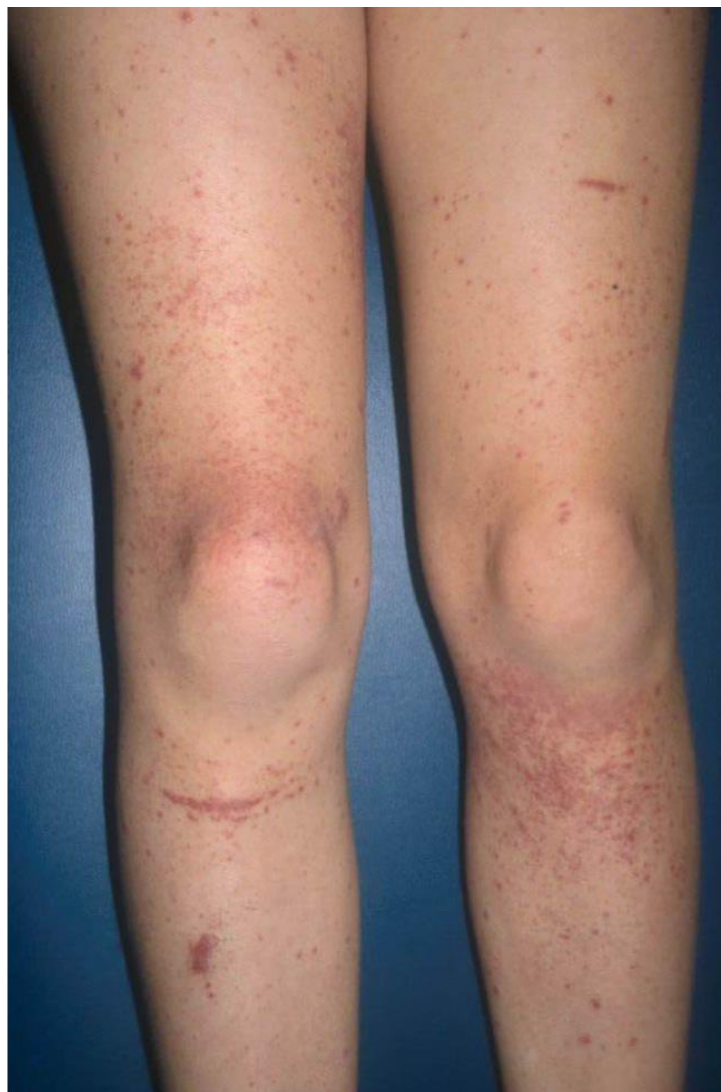

Q65



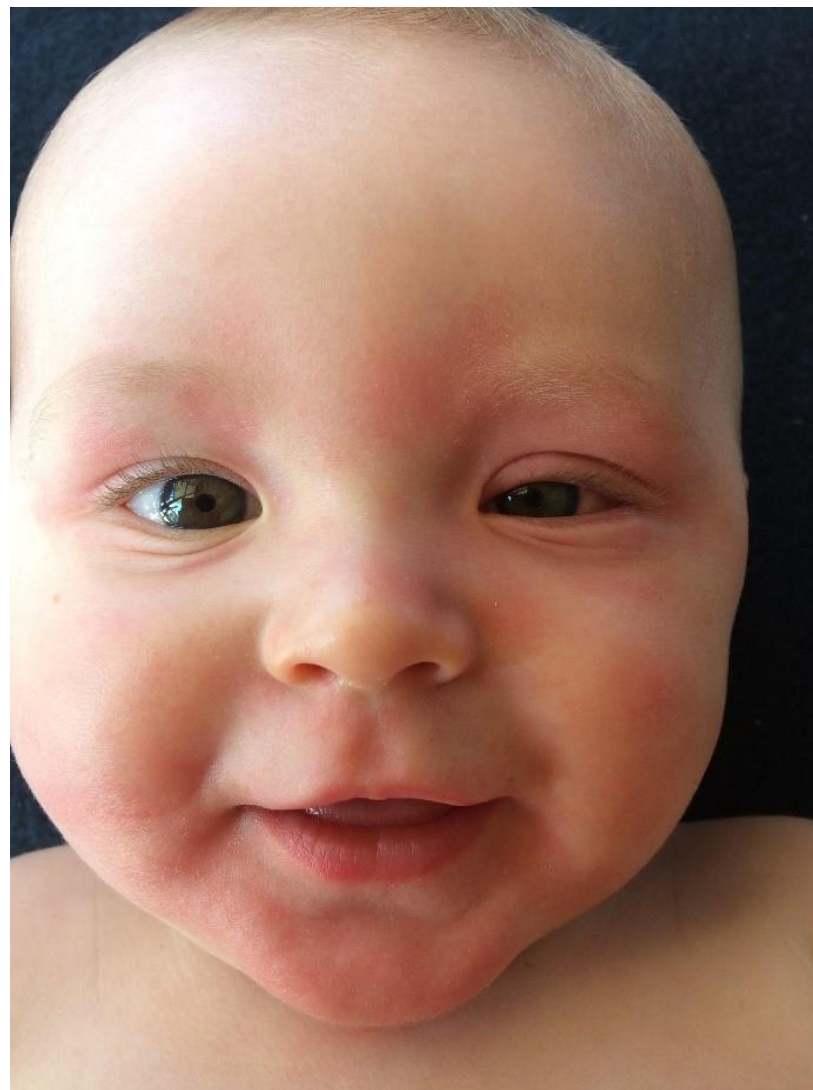

Q73

